Radiological Anatomy of the Heart



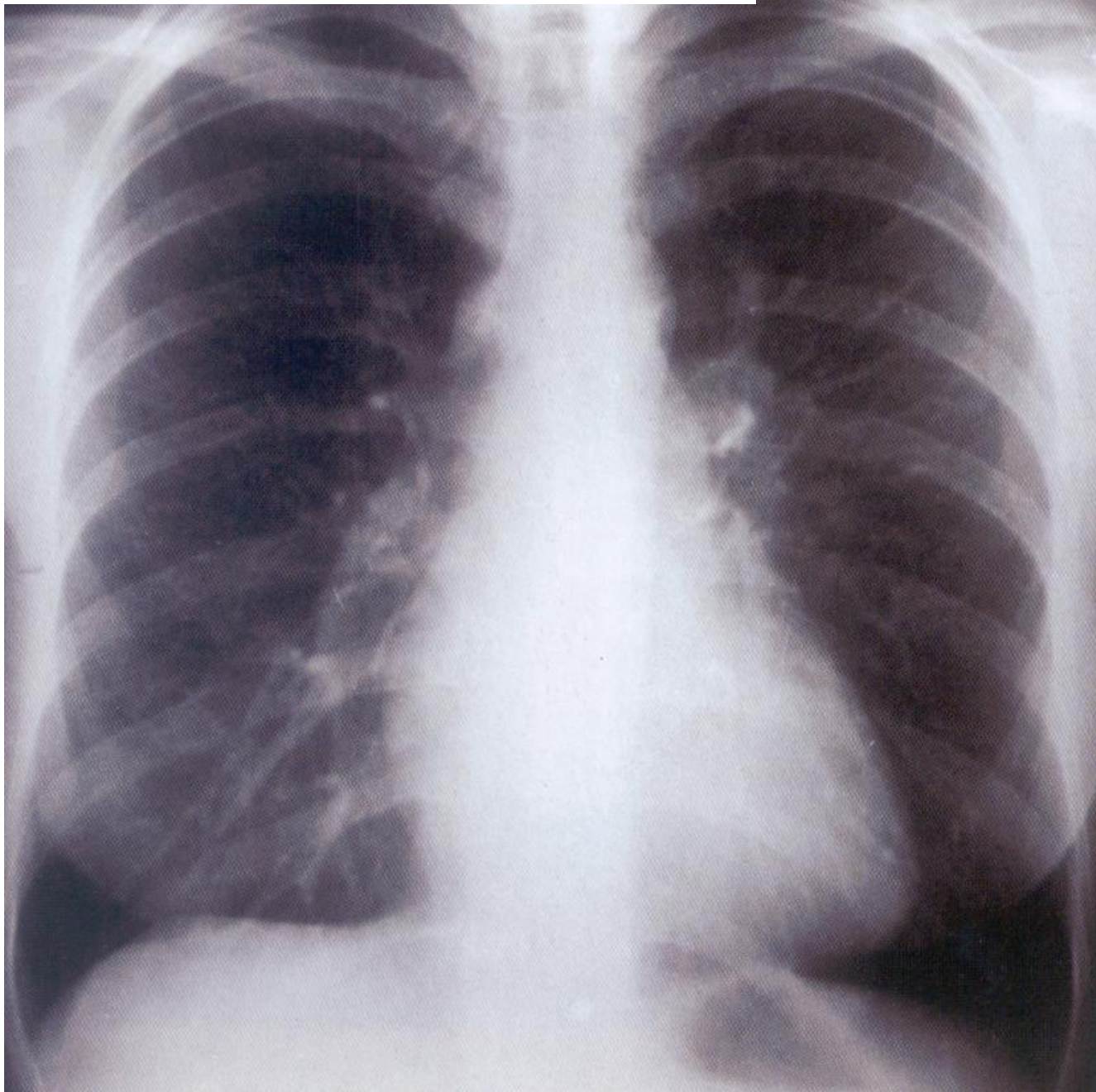

Radiological Anatomy of the Heart



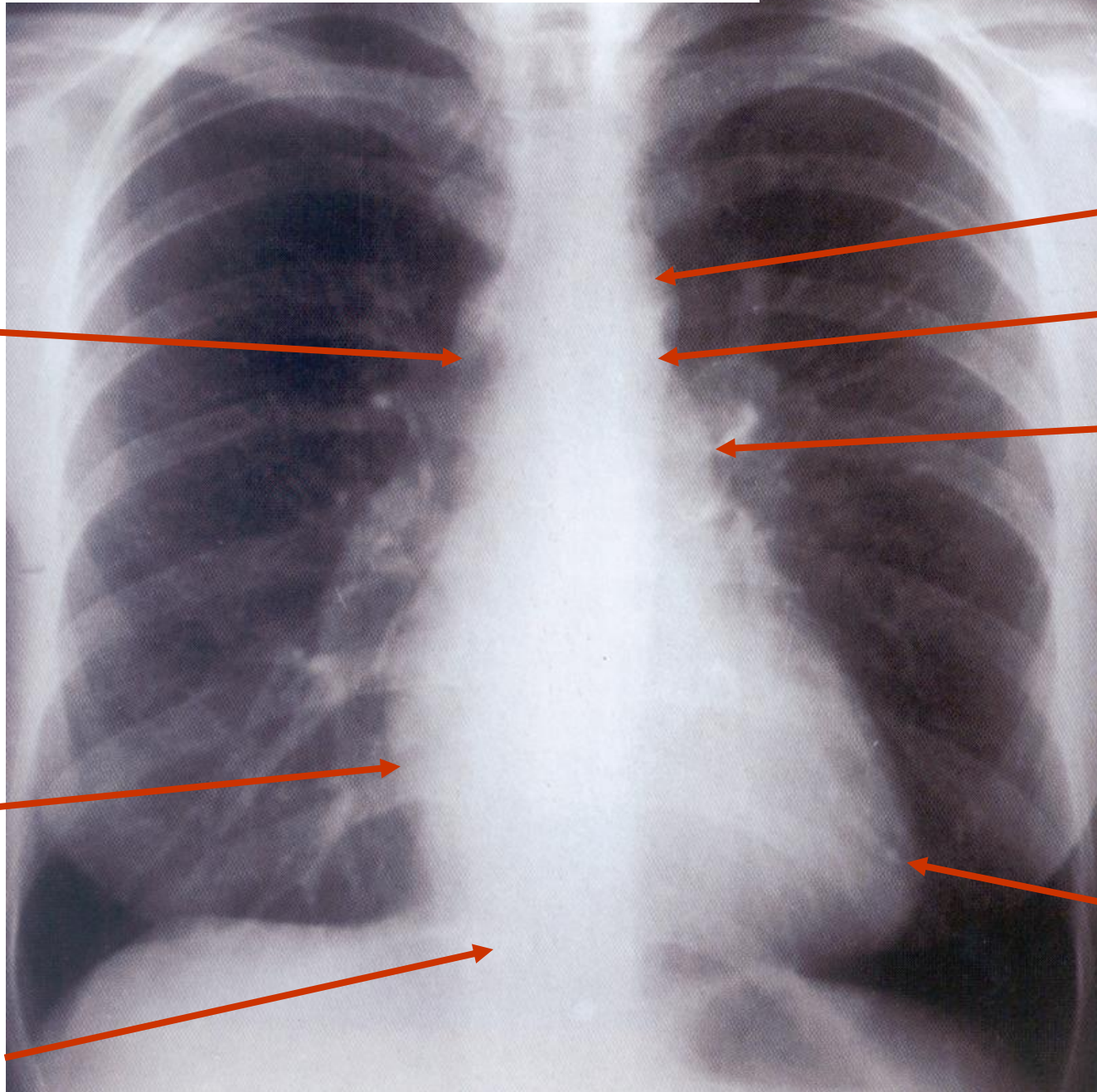

aortic
arch

pulm.
trunk

left atrium

left
ventr.

sup. vena
cava

right
atrium

right
ventr.

Radiological Anatomy of the Heart



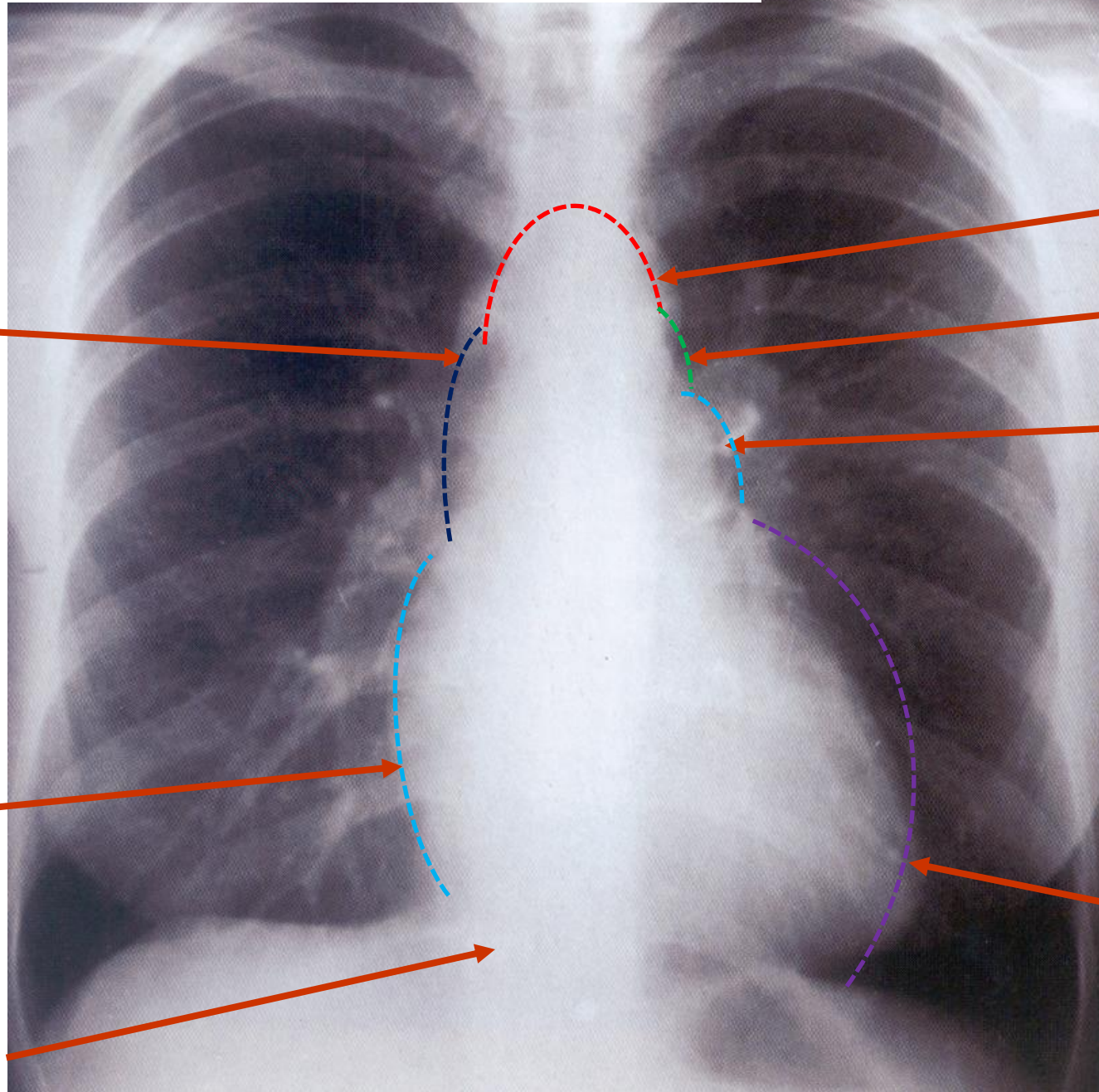

aortic
arch

pulm.
trunk

left atrium

left
ventr.

sup. vena
cava

right
atrium

right
ventr.

Radiological Anatomy of the Heart

